# The Horse's Skeleton



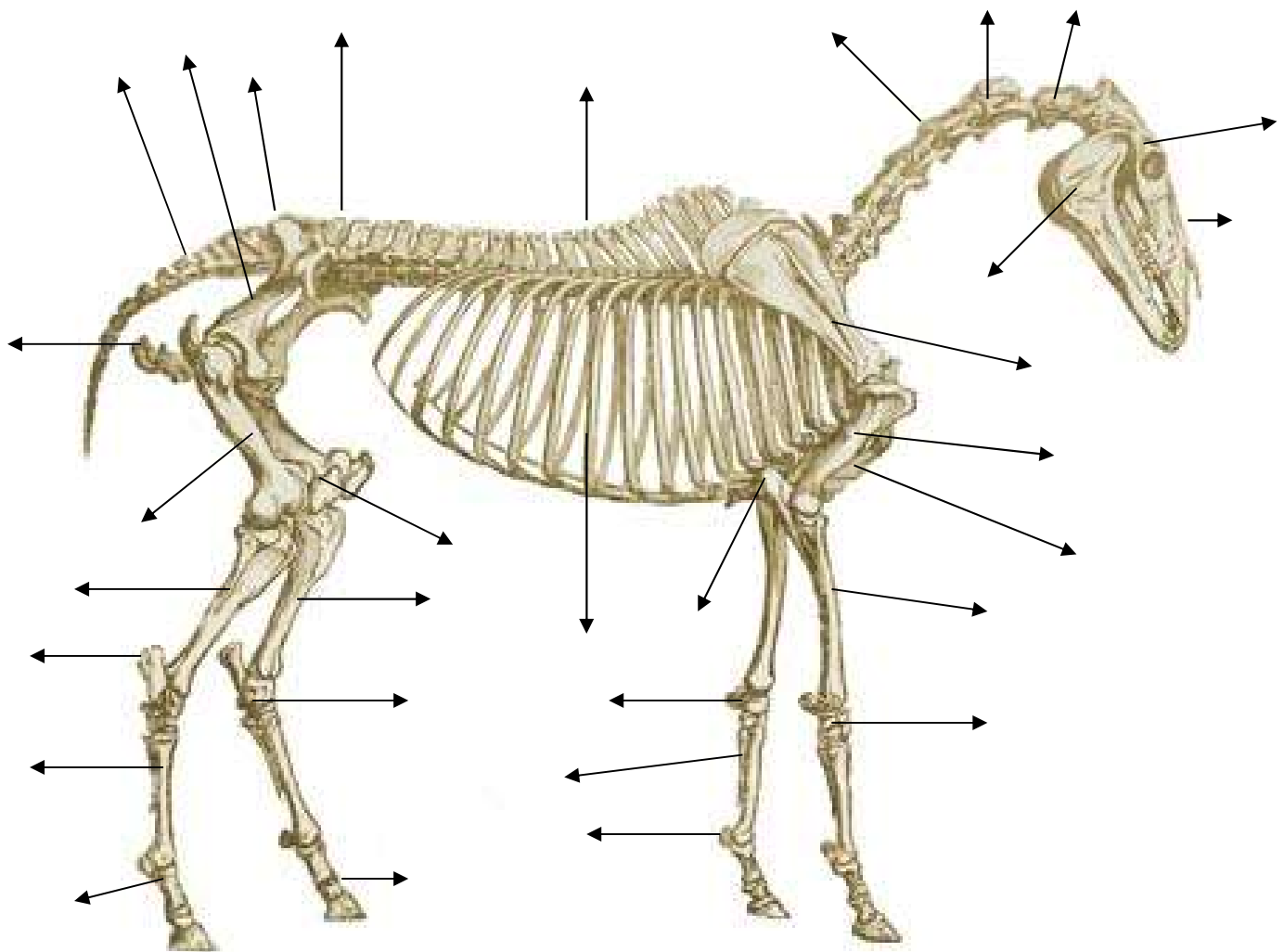

Cannon Bone  
Os Calcis  
Tibia  
Sesamoid  
Scapula  
Nasal Bone  
Patella

Splint Bone  
Tarsal  
Fibula  
Ribs  
Mandible  
Short Pastern  
Femur

Pedal Bone  
Carpal  
Illium  
Sternum  
Orbit  
Long Pastern

Humerus  
Radius  
Ischium  
Ulna  
Pisiform  
Long Pastern

Vertebrae  
Thoracic  
Coccygeal

Lumbar  
Atlas

Sacral  
Axis

Cervical

## Horse's Digestive system

Complete the Horse's Digestive systems names!

W \_ \_ \_ \_ E \_ \_

L \_ \_ S

I \_ C \_ \_ \_ \_ \_

T \_ \_ G \_ \_

M \_ \_ \_ \_ S

P H \_ \_ \_ \_ \_

O \_ \_ O \_ \_ \_ \_ \_

S \_ \_ \_ \_ \_ H

S \_ \_ \_ \_ I \_ \_ \_ \_ \_ E

L \_ \_ \_ \_ I \_ \_ \_ \_ \_ E

R \_ \_ T \_ \_

A \_ \_ \_ \_

# Points of a Horse



**BICTON**  
COLLEGE



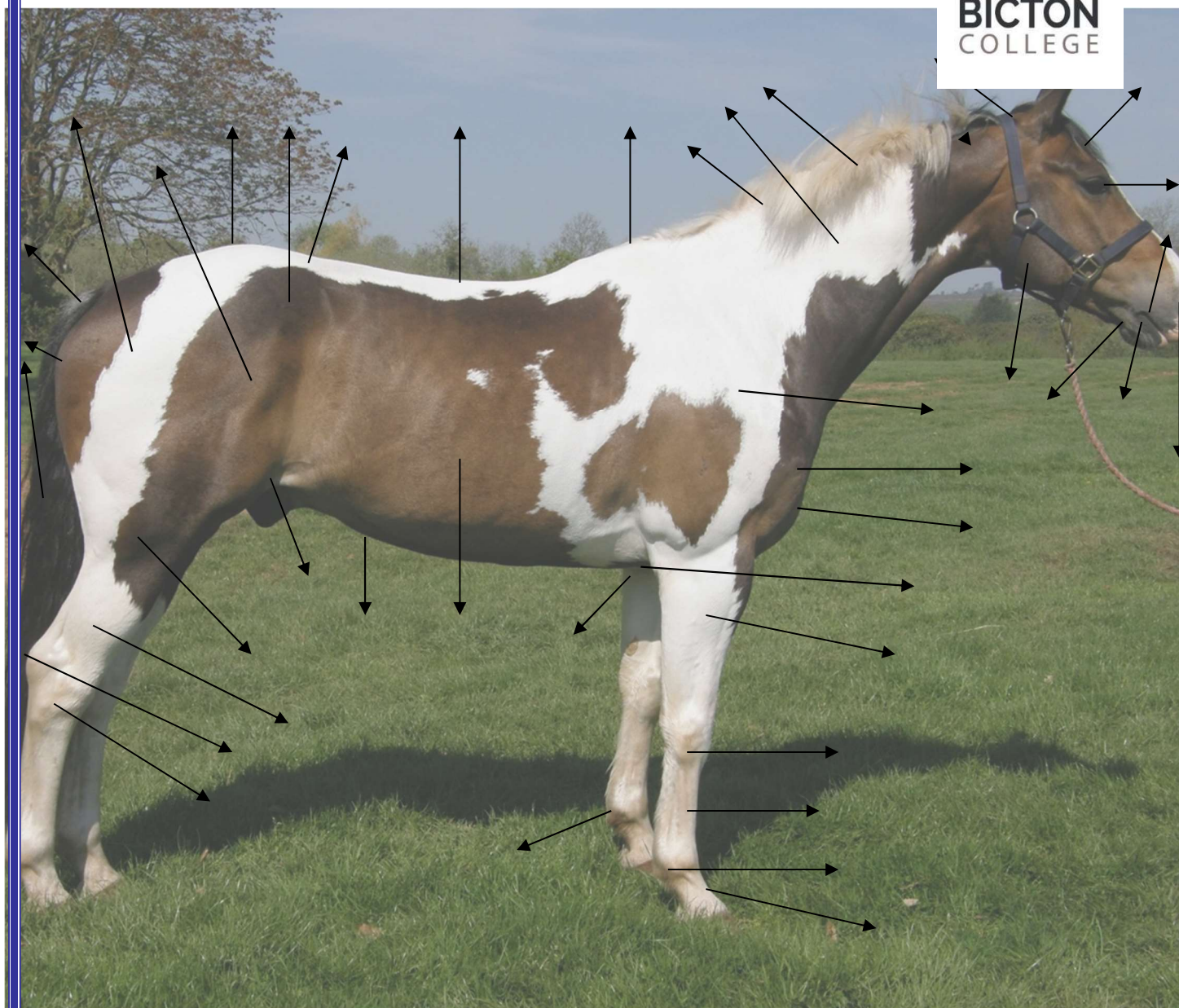

Fetlock  
Cannon  
Hock  
Point of Hock  
Second thigh  
Muzzle  
Thigh  
Stifle  
Pastern  
Knee  
Ergot  
Fore arm  
Chest

Elbow  
Shoulder  
Point of shoulder  
Jugular groove  
Cheek  
Loins  
Nostril  
Chin groove  
Eye  
Forehead  
Flanks  
Ears  
Poll

Mane  
Crest  
Neck  
Back  
Lips  
Croup  
Hind quarters  
Tail  
Dock  
Point of hip  
Point buttock  
Belly  
Ribs

Withers